# Mongolia: Liver and intrahepatic bile duct Cancer

Naiset, 2022



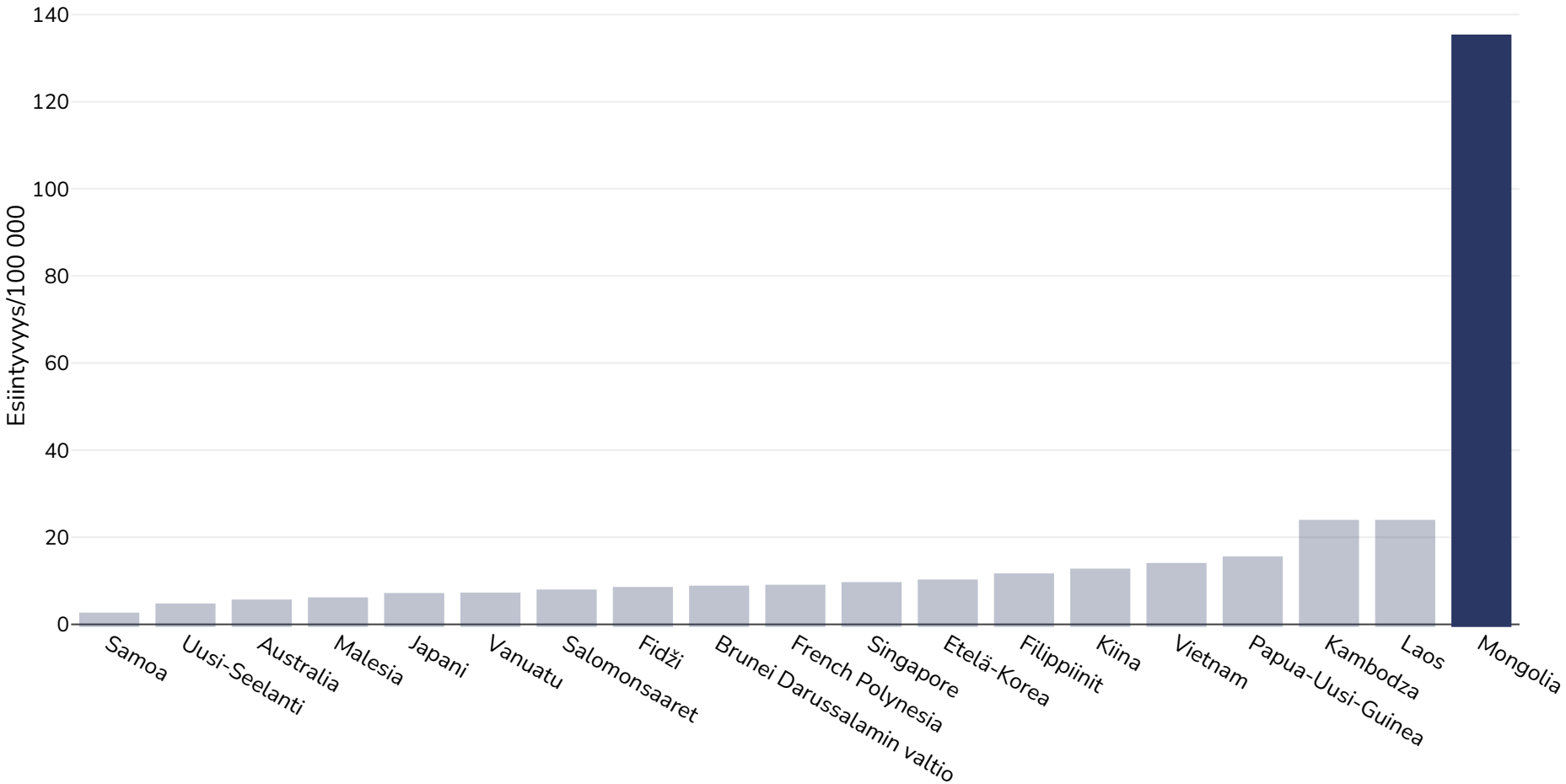

|              |                                                                                                                                                                                                                                                                                                                                      |
|--------------|--------------------------------------------------------------------------------------------------------------------------------------------------------------------------------------------------------------------------------------------------------------------------------------------------------------------------------------|
| Ikä:         | 20+                                                                                                                                                                                                                                                                                                                                  |
| Peittoalue:  | Kansallinen                                                                                                                                                                                                                                                                                                                          |
| Viitteet:    | Ferlay J, Ervik M, Lam F, Laversanne M, Colombet M, Mery L, Piñeros M, Znaor A, Soerjomataram I, Bray F (2024).Global Cancer Observatory: Cancer Today. Lyon, France: International Agency for Research on Cancer. Available from: <a href="https://gco.iarc.who.int/today">https://gco.iarc.who.int/today</a> , accessed [16.07.24] |
| Määritelmät: | Incidence per 100,000                                                                                                                                                                                                                                                                                                                |