# Катар: Liver and intrahepatic bile duct Cancer

Мъже, 2022



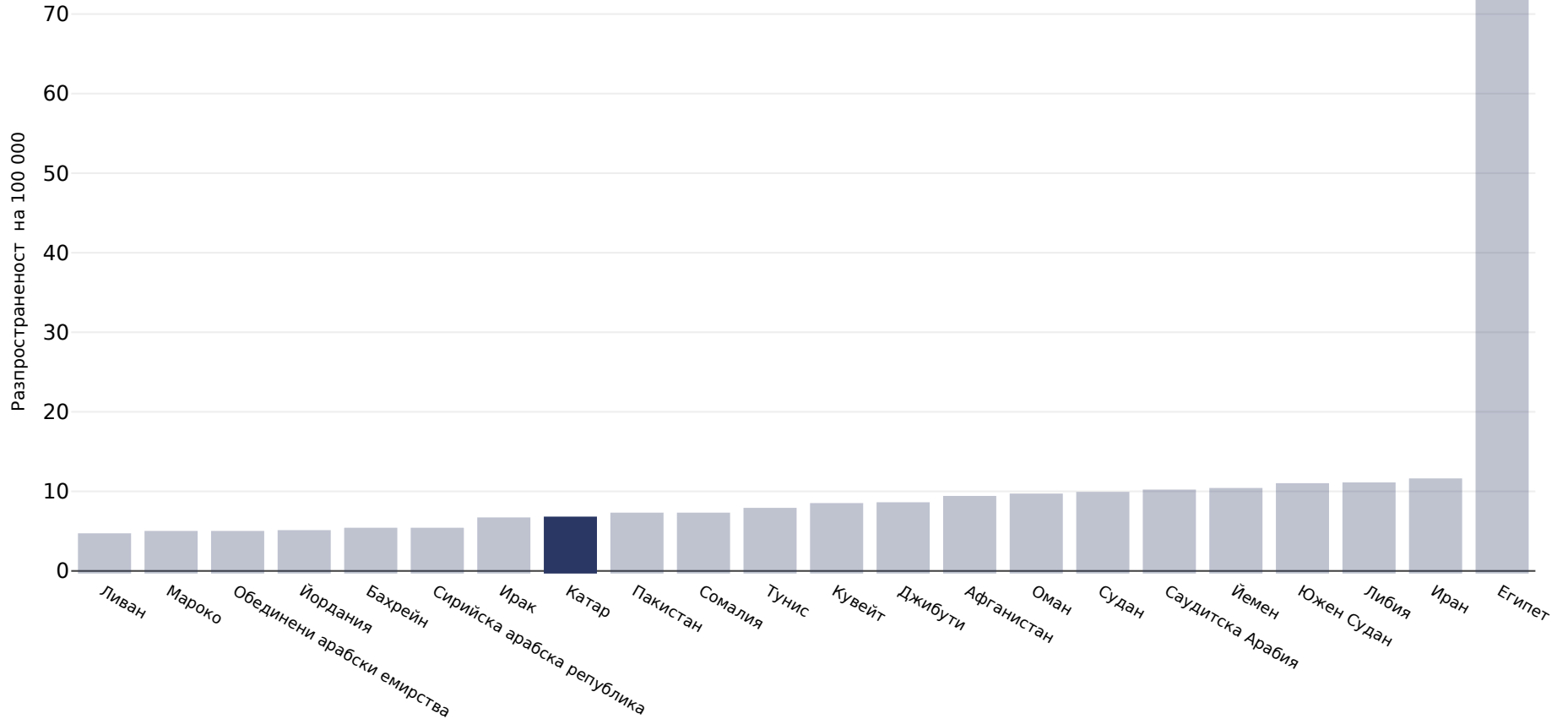

|                 |                                                                                                                                                                                                                                                                                                                                      |
|-----------------|--------------------------------------------------------------------------------------------------------------------------------------------------------------------------------------------------------------------------------------------------------------------------------------------------------------------------------------|
| Възраст:        | 20+                                                                                                                                                                                                                                                                                                                                  |
| Обхваната зона: | Национално                                                                                                                                                                                                                                                                                                                           |
| Референции:     | Ferlay J, Ervik M, Lam F, Laversanne M, Colombet M, Mery L, Piñeros M, Znaor A, Soerjomataram I, Bray F (2024).Global Cancer Observatory: Cancer Today. Lyon, France: International Agency for Research on Cancer. Available from: <a href="https://gco.iarc.who.int/today">https://gco.iarc.who.int/today</a> , accessed [16.07.24] |
| Определения:    | Incidence per 100,000                                                                                                                                                                                                                                                                                                                |